BANDAVARAPU KRISHNAMURTHY 19/09/2024 10:58:35

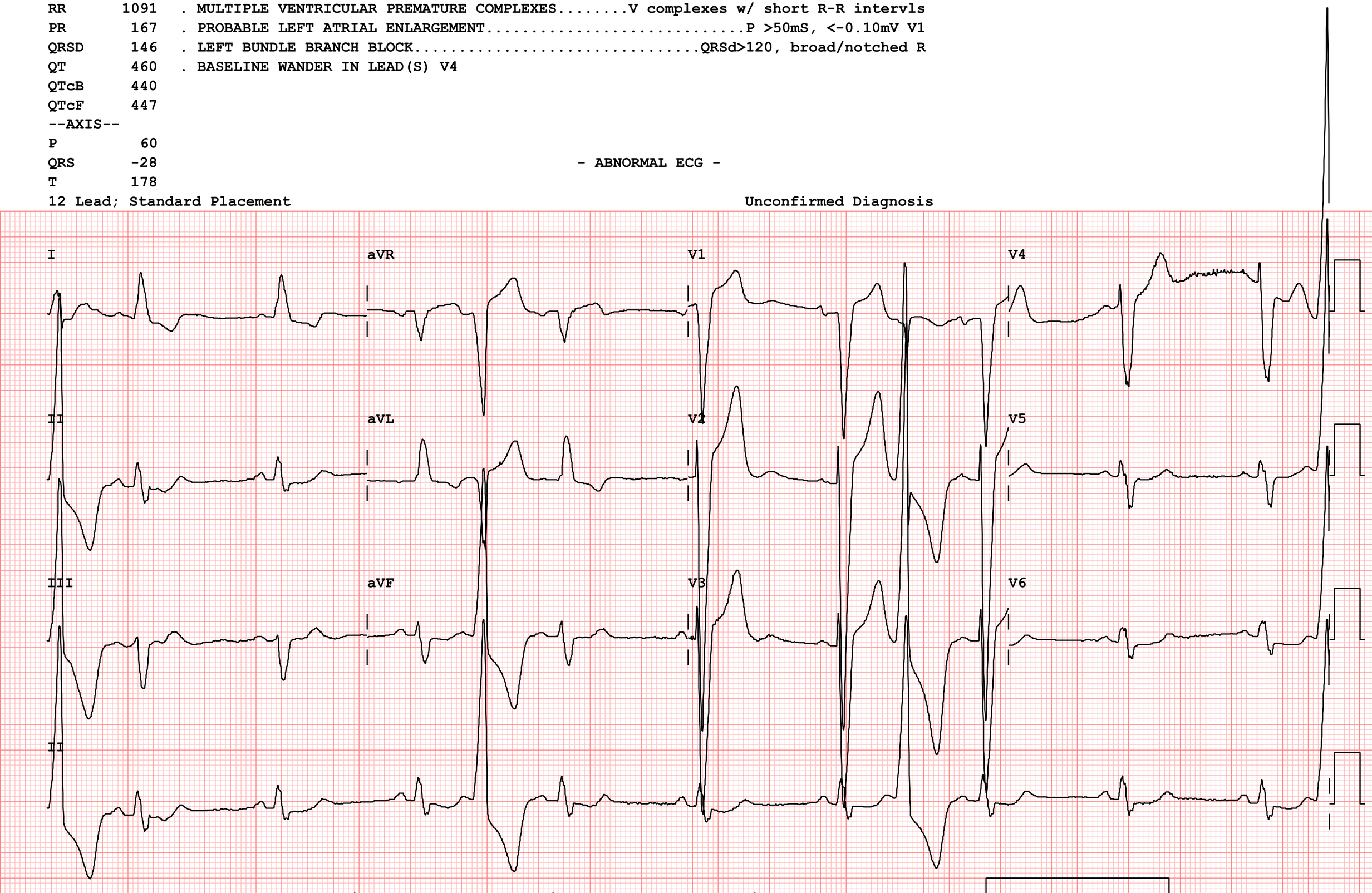
80 Years Male SRINIVASA HEART CENTRE,HNK,WGL.

Rate	55	. SINUS RHYTHM.....normal P axis, V-rate 50- 99
RR	1091	. MULTIPLE VENTRICULAR PREMATURE COMPLEXES.....V complexes w/ short R-R intervls
PR	167	. PROBABLE LEFT ATRIAL ENLARGEMENT.....P >50mS, <-0.10mV V1
QRSD	146	. LEFT BUNDLE BRANCH BLOCK.....QRSd>120, broad/notched R
QT	460	. BASELINE WANDER IN LEAD(S) V4
QTcB	440	
QTcF	447	
--AXIS--		
P	60	
QRS	-28	
T	178	

- ABNORMAL ECG -

12 Lead; Standard Placement

Unconfirmed Diagnosis



Device: Speed: 25 mm/sec Limb: 10 mm/mV Chest: 10.0 mm/mV F 60~ 0.15-150 Hz 100B CL P?